Koichi NAKANO, et al National Stage of PCT/JP2004/015784 DIAGNOSTIC REAGENT FOR.... April 27, 2006 Joseph J. Ruch, Jr. 202-293-7060 Q94286 1 of 3

[Fig. 1]

fluorescence staining



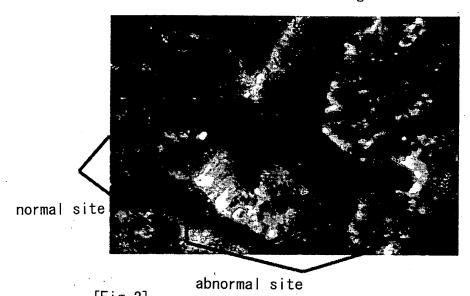

[Fig. 2]

haematoxylin-eosin staining



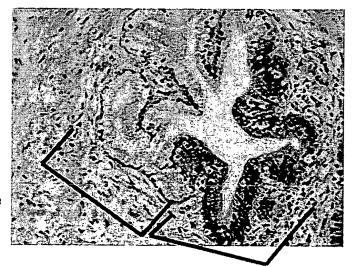

normal site

abnormal site

BEST AVAILABLE COPY

2/3

[Fig.3]

[Fig.4]

Koichi NAKANO, et al National Stage of PCT/JP2004/015784 DIAGNOSTIC REAGENT FOR.... April 27, 2006 Joseph J. Ruch, Jr. 202-293-7060 Q94286 3 of 3

[Fig.5]
HeLa
(Cervical adenocarcinoma)



[Fig.6]
C33A
(Cervical squamous carcinoma)



[Fig.7]
Oral squamous cells
(negative control)



BEST AVAILABLE COPY